3D MRI Analyses Clarify that Pathologic Myopia is Caused by Eye Globe Deformity

THE PREVALENCE OF myopia (short-sightedness or near-sightedness) has rapidly increased worldwide, especially in East Asia. In urban areas in Asian countries, 80-90% of children completing high school are now myopic, whereas 10-20% can have pathologic myopia. People with pathologic myopia are at a substantially increased risk of potentially blinding myopic pathologies, which are not prevented by optical correction. Thus, pathologic myopia is a major cause of legal blindness worldwide.

The visual impairment in pathologic myopia is caused by development of vision-threatening complications in the retina and optic nerve. Most of these lesions are difficult to treat and it has long been unclear why and how pathologic myopia develops such vision-threatening complications.

TMDU is the home of the High Myopia Clinic, which was established by Honorary Professor Takashi Tokoro in 1974 as the world's only clinic specific to high myopia. Through our clinical experience, we have considered that pathologic myopia is not a simple exaggeration of myopia, but pathologic myopia might accompany severe eye deformity especially in the posterior segment of the eye. And such deformity of the eye can mechanically damage the nervous tissue inside the eye, such as neural retina and



Kyoko Ohno-Matsui

MD
Associate Professor,
Ophthalmology and Visual Science, Graduate School of Medical and Dental Sciences, TMDU

the optic nerve.

To visualize the entire eye shape, we used 3-dimensional high-resolution magnetic resonance imaging (3D MRI). Volume renderings of the T2-weighted images were done on a computer workstation. The globe margins were then identified semiautomatically, and the tissues outside the globes were removed. To analyze the eye shape quantitatively and objectively, we developed a software in collaboration of Dai Nippon Printing Company (DNP). The software incorporates six views of each 3D MRI image and automatically analyzes several parameters, including symmetry and pointedness of the posterior segment of the eye.

Our results demonstrate that normal eyes (without myopia) showed a completely spherical eye globe (Fig. 1). A normal eye is symmetrical in all directions. In contrary, there are different ocular shapes in eyes with pathologic myopia, and the difference in the ocular shape is correlated with the development of vision-threatening conditions in eyes with pathologic myopia. The



Ikuro Morita

PhD
Vice President, TMDU
Professor and Chairman, Cellular Physiological Chemistry, Graduate School of Medical and Dental Sciences, TMDU

eye deformity in pathologic myopia was classified into four distinct patterns: nasally-distorted type, temporally-distorted type, cylinder type, and barrel type (Fig. 2). Among these four types of eye deformity, optic nerve damage was significantly more frequently observed in eyes with a temporally distorted shape.

This study clarified that an important feature of pathologic myopia lies in eye deformity, especially in deformity of the posterior segment of the eye. The eye contains central nervous tissue (retina and optic nerve) just as the brain does. Unlike the hard skull bone which protects the brain, the eye wall is made of collagen fibers and is less rigid. Thus, an eye deformity can directly damage the retina and optic nerve, and this causes an impairment of vision. Pathologic myopia is probably the only disease which causes an acquired deformity of the eye.

Based on the findings obtained by 3D MRI analyses, our team is currently developing novel therapies to treat and prevent eye deformities. For this purpose, we are using a modified printing technique which we have long collaborated with DNP, and are transferring the collagen sheet with amniotic membrane into the deformed eye shell. We are also injecting stem cells into the space between the retina and sclera. We believe that this treatment will be a fundamental treatment against pathologic myopia and will rescue many patients worldwide who suffer from severe vision loss due to pathologic myopia.

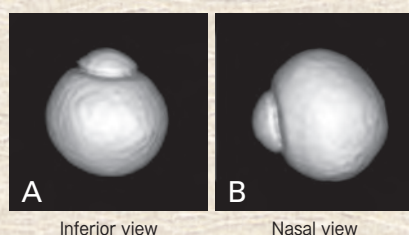

Fig. 1: 3D MRI images of a normal eye
Normal eyes are spherical.

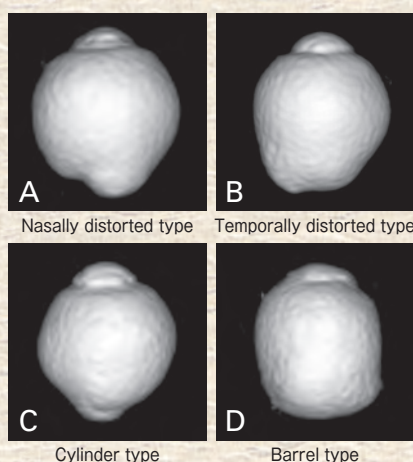

Fig. 2:
Four eye deformity patterns of pathologic myopia (inferior view of the right eye)